

# Axial and Appendicular Bones

## Axial Bones

These are the bones that form the trunk of the body. The cranium is included in this definition.

## Appendicular Bones

These are bones that form *appendages* to the body, i.e. arms and legs.

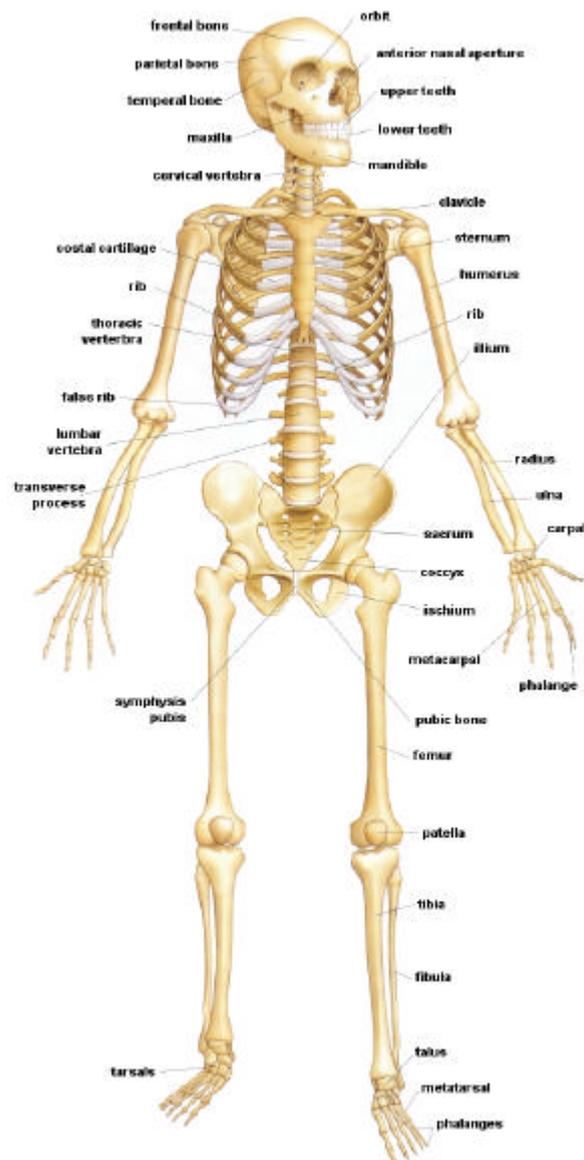

Fig.1 Bones of the Body. (anterior)

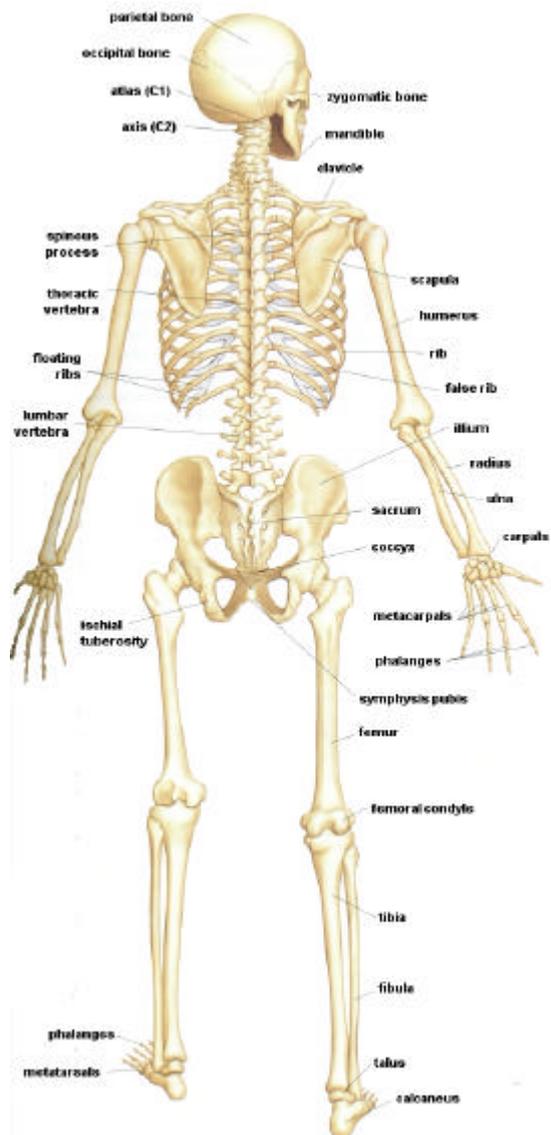

Fig.2 Bones of the Body. (posterior)